The prognostic activity of acylglycerol kinase immunohistochemical expression in colon adenocarcinoma patients

Marlena Brzozowa-Zasada¹, Józef Kurek², Marek Kucharzewski³, Katarzyna Stęplewska⁴

¹Department of Histology and Cell Pathology in Zabrze, Faculty of Medical Sciences in Zabrze, Medical University of Silesia in Katowice, Poland

²Department of Surgery, Municipal Hospital, Jaworzno, Poland

³Faculty of Health Sciences, Jan Dlugosz University of Czestochowa, Czestochowa, Poland

⁴Department of Pathology, Institute of Medical Sciences, University of Opole, Opole, Poland

Gastroenterology Rev 2023; 18 (4): 430–436 DOI: https://doi.org/10.5114/pg.2023.133477

Key words: colon adenocarcinoma, acylglycerol kinase, anti-cancer treatment, overall survival.

Address for correspondence: Dr Marlena Brzozowa-Zasada, Department of Histology and Cell Pathology in Zabrze, Faculty of Medical Sciences in Zabrze, Medical University of Silesia in Katowice, Poland, phone: +48 32 2722842, e-mail: marlena.brzozowa@op.pl

Abstract

Introduction: Adenocarcinoma of the colon and rectum (COAD) is one of the most commonly diagnosed cancers of the gastrointestinal system. Acylglycerol kinase (AGK) is a known lipid kinase producing lysophosphatidic acid (LPA) from monoacylglycerol. It is widely expressed in the heart, brain, kidney, and muscle. Moreover, AGK is a significant cancer-related gene and is upregulated in many human malignancies, e.g. prostate cancer, breast cancer, oral squamous cell carcinoma, hepatocellular carcinoma, and renal carcinoma. However, the expression pattern and clinical significance of AGK in colon adenocarcinoma patients, especially in individuals living in Europe, remain unclear.

Aim: The current study investigated the expression of AGK protein in colon adenocarcinoma samples to assess its prognostic significance by correlating its immunohistochemical expression with the clinicopathological variables and survival of individuals living in Poland.

Material and methods: Tissue specimens were received from 110 colon adenocarcinoma patients who underwent surgical resection at the Municipal Hospital in Jaworzno in 2013–2015. The paraffin-embedded specimens were cut into 4-µm-thick sections and incubated with rabbit polyclonal antibody to AGK (final dilution 1 : 500) (Invitrogen; cat. number PA5-28566).

Results and conclusions: AGK was strongly expressed in colon adenocarcinoma tissues in comparison to non-pathological colon specimens. The high level of AGK immunoexpression was demonstrated to be clearly correlated with the malignancy-related clinicopathological factors and 5-year overall survival rate of patients.

Introduction

Adenocarcinoma of the colon and rectum (COAD) is one of the most commonly diagnosed cancers of the gastrointestinal system. It is thought that by 2030 more than 2.2 million new cases will be diagnosed and 1.1 million deaths will occur because of this type of cancer [1]. Unfortunately, despite adequate surgical therapies and chemotherapies, the 5-year survival rate of patients is still low. It is worth noting that the 5-year survival rate for patients diagnosed early is approximately 90%,

whereas for patients with late diagnosis it is only 10%. This may indicate that metastasis is a critical cause of death among patients suffering from this type of cancer [2]. Therefore, special attention should be paid to search for factors that may function as prognostic markers for COAD patients.

Acylglycerol kinase (AGK) is a known lipid kinase, which produces lysophosphatidic acid (LPA) from monoacylglycerol. It is widely expressed in the heart, brain, kidney, and muscle [3]. Some studies revealed that AGK is a significant cancer-related gene and is upregulated in many human malignancies, e.g. prostate cancer [4], breast cancer [5, 6], oral squamous cell carcinoma [7, 8], hepatocellular carcinoma [9], and renal carcinoma [10]. In prostate cancer tissues the high expression of AGK is correlated with proliferation and migration [11, 12]. AGK directly interacts with the JH2 domain to relieve inhibition of JAK2 and activate JAK2/STAT3 signalling in oesophageal squamous cell carcinoma (ESCC) [13]. AGK activates JAK2/STAT3 signalling, thus promoting transcription of FOXM1 and eventually enhancing the drug resistance of nasopharyngeal cancer cells [14]. However, the expression pattern and clinical significance of AGK in colon adenocarcinoma patients, especially in individ-

Aim

The current study investigated the expression of AGK protein in colon adenocarcinoma samples from proximal and distal parts of the colon to assess its prognostic significance by correlating its immunohistochemical expression with the clinicopathological variables and survival of individuals living in Europe.

Material and methods

uals living in Europe, remain unclear.

Tissue samples

Tissue specimens were received from 110 colon adenocarcinoma patients who underwent surgical resection at the Municipal Hospital in Jaworzno in 2013– 2015. The exclusion criteria were as follows: (1) history of previous malignant disease, (2) familial adenomatous polyposis, (3) inflammatory bowel disease, (4) preoperative anti-cancer treatment, and (5) evidence of distant metastasis. The clinicopathological characteristics obtained from the medical records were as follows: age, gender, location of tumour, grade of tumour differentiation, depth of invasion, angioinvasion, regional lymph node involvement, perineural invasion, operation record, treatment record, recurrence, and vital status at the last follow-up date.

The specimens belonged to 56 men and 54 women (mean age: 63; range: 49–71 years). Tumours were located in the proximal part of the colon in 56 cases and in the distal part of the colon in 54. Three levels of differentiation were used to classify the grading as follows: well differentiated (G1), 44 (40 %) cases; moderately differentiated (G2), 40 (36.36%) cases; and poorly differentiated (G3), 26 (23.64%) cases (Table I).

Immunohistochemical staining

For the immunohistochemical studies the paraffin-embedded specimens were cut into 4- μ m-thick sections, fixed on Polysine slides, deparaffinized in xylene, and rehydrated through a graded series of alcohol. To retrieve the antigenicity, the tissue sections were treated twice with microwaves in a 10 mM citrate buffer (pH 6.0) for 8 min each. Subsequently, sections were incubated with rabbit polyclonal antibody to AGK (final dilution 1 : 500) (Invitrogen; cat. number PA5-28566).

Table I. Demographic, clinical, and tumour-related characteristics of patients included in the study (n = 110)

Age [years]: ≤ 62 53 48.18 ≥ 63 57 51.82 M \pm SD 60.73 \pm 13.56 Me [Q1-Q3] 63 [49-71] MinMax. 34-87 Gender: Females 54 49.09 Males 56 50.91 Location of tumour: Proximal colon 56 50.91 Distal colon 54 49.09 Rectum 0 0.00 Gender: G1 44 40.00 G2 40 36.36 G3 26 23.64 Depth of invasion: T1/T2 61 55.45 T3/T4 49 44.55 Size of primary tumour [cm]: ≤ 9 58 52.73 ≥ 10 52 47.27 M \pm SD 9.23 \pm 3.60 Me [Q1-Q3] 9 [6-12] MinMax. 3-17 Mo 58 52.73 Yes 52 47.27	Parameter	N	%	
≥ 63 57 51.82 M ± SD 60.73 ±13.56 Me [Q1-Q3] 63 [49-71] MinMax. 34-87 Gender: Females 54 49.09 Males 56 50.91 Location of tumour: Proximal colon 56 50.91 Distal colon 54 49.09 Rectum 0 0.00 Grade:	Age [years]:			
M ± SD 60.73 ± 13.56 Me [Q1-Q3] $63 [49-71]$ MinMax. $34-87$ Gender: Females 54 49.09 Males 56 50.91 Location of tumour: Proximal colon 56 50.91 Distal colon 54 49.09 Rectum 0 0.00 Grade: Image: Color of tumour (Color of Color o	≤ 62	53	48.18	
Me [Q1-Q3] $63 [49-71]$ MinMax. $34-87$ Gender: Females 54 49.09 Males 56 50.91 Location of tumour: Proximal colon 56 50.91 Distal colon 54 49.09 Rectum 0 0.00 Grade: Image: I	≥ 63	57	51.82	
MinMax. 34-87 Gender: Females 54 49.09 Males 56 50.91 Location of tumour: Proximal colon 56 50.91 Distal colon 54 49.09 Rectum 0 0.00 Grade: Image: Colon 54 49.09 Rectum 0 0.00 0.00 Grade: Image: Colon 54 49.09 Go and colon 54 49.09 0.00 Grade: Image: Colon 0 0.00 0.00 Grade: Image: Colon 54 49.09 0.00 Go and colon 54 49.09 0.00 0.00 Grade: Image: Colon 52 23.64 0.00 0.00 Depth of invasion: Image: Colon 52 47.27 0.00 53 52.73 0.00 0.00 0.00 0.00 0.00 0.00 0.00 0.00 0.00 0.00 0.00 <td< td=""><td>M ± SD</td><td>60.73</td><td>±13.56</td></td<>	M ± SD	60.73	±13.56	
Gender: Females 54 49.09 Males 56 50.91 Location of tumour: Proximal colon 56 50.91 Distal colon 54 49.09 Rectum 0 0.00 Grade: Image: Colon 54 49.09 Gath 44 40.00 62 23.64 Depth of invasion: Image: Colon 55.45 52.73 T1/T2 61 55.45 55.45 T3/T4 49 44.55 Size of primary tumour [cm]: S2 47.27 M ± SD 9.23 ± 3.60 Me Me [Q1-Q3] 9 [6-12] MinMax. 3-17 Angioinvasion: S2 47.27 No 58 52.73 Yes 52 47.27	Me [Q1–Q3]	63 [4	49–71]	
Females 54 49.09 Males 56 50.91 Location of tumour: 70 Proximal colon 56 50.91 Distal colon 54 49.09 Rectum 0 0.00 Grade: 61 G2 40 36.36 G3 26 23.64 Depth of invasion: T1/T2 61 55.45 T3/T4 49 44.55 Size of primary tumour [cm]: \leq 9 58 52.73 \geq 10 52 47.27 M ± SD 9.6-12] MinMax. 3-17 Angioinvasion: No 58 52.73 Yes 52 47.27	Min.–Max.	34	-87	
Males 56 50.91 Location of tumour: Proximal colon 56 50.91 Distal colon 54 49.09 Rectum 0 0.00 Grade:	Gender:			
Location of tumour: Froximal colon 56 50.91 Distal colon 54 49.09 Rectum 0 0.00 Grade: 44 40.00 G2 40 36.36 G3 26 23.64 Depth of invasion: 1 55.45 T3/T4 49 44.55 Size of primary tumour [cm]: 5 9 ≤ 9 58 52.73 ≥ 10 52 47.27 M \pm SD 9.23 ± 3.60 9 MinMax. 3-17 3 Angioinvasion: No 58 52.73 No 58 52.73 Yes 52 47.27	Females	54	49.09	
Proximal colon5650.91Distal colon5449.09Rectum00.00Grade: $(3, -)$ $(3, -)$ G14440.00G24036.36G32623.64Depth of invasion:T1/T26155.45T3/T44944.55Size of primary tumour [cm]: ≤ 9 5852.73 ≥ 10 5247.27M \pm SD9.23 ± 3.60 Me [Q1-Q3]9 [6-12]MinMax. $3-17$ Angioinvasion:No5852.73Yes5247.27	Males	56	50.91	
$\begin{tabular}{ c c c } \hline Distal colon & 54 & 49.09 \\ \hline Rectum & 0 & 0.00 \\ \hline Rectum & 0 & 0.00 \\ \hline Rectum & 0 & 0.00 \\ \hline \hline Rectum & 0 & 0.00 \\ \hline \hline$	Location of tumour:			
Rectum 0 0.00 Grade: [] 44 40.00 G2 40 36.36 G3 26 23.64 Depth of invasion: [] [] T1/T2 61 55.45 T3/T4 49 44.55 Size of primary tumour [cm]: [] [] \leq 9 58 52.73 \geq 10 52 47.27 M ± SD 9.23 ± 3.60 Me [Q1-Q3] 9 [6-12] MinMax. 3-17 Angioinvasion: [] No 58 52.73 Yes 52 47.27	Proximal colon	56	50.91	
Grade: G1 44 40.00 G2 40 36.36 G3 26 23.64 Depth of invasion: 1 55.45 T3/T4 49 44.55 Size of primary tumour [cm]: \leq 9 \leq 9 58 52.73 \geq 10 52 47.27 M \pm SD 9.23 \pm 3.60 Me [Q1–Q3] 9 [6–12] MinMax. 3–17 3–17 Angioinvasion: No 58 52.73 No 58 52.73 Yes 52 47.27	Distal colon	54	49.09	
$\begin{tabular}{ c c c c } \hline G1 & 44 & 40.00 \\ \hline G2 & 40 & 36.36 \\ \hline G3 & 26 & 23.64 \\ \hline \hline \\ \hline $	Rectum	0	0.00	
$ \begin{array}{c c c c c c } \hline G2 & 40 & 36.36 \\ \hline G3 & 26 & 23.64 \\ \hline \\ $	Grade:			
G32623.64Depth of invasion:T1/T26155.45T3/T44944.55Size of primary tumour [cm]: ≤ 9 5852.73 ≥ 10 5247.27M \pm SD9.23 ± 3.60 Me [Q1-Q3]MinMax.3-17Angioinvasion:No5852.73Yes5247.27	G1	44	40.00	
Depth of invasion: 61 55.45 T1/T2 61 55.45 T3/T4 49 44.55 Size of primary tumour [cm]: \leq 9 58 52.73 \geq 10 52 47.27 M ± SD 9.23 ± 3.60 Me [Q1-Q3] 9 [6-12] MinMax. 3-17 Angioinvasion: No 58 52.73 Yes 52 47.27	G2	40	36.36	
$\begin{tabular}{ c c c c } \hline T1/T2 & 61 & 55.45 \\ \hline T3/T4 & 49 & 44.55 \\ \hline Size of primary tumour [cm]: & & & \\ \hline \hline & & & \\ \hline & & & \\ \hline & & & \\ \hline \hline \hline \\ \hline \hline & & & \\ \hline \hline \hline \\ \hline \hline \\ \hline \hline \hline \\ \hline \hline \hline \\ \hline \hline \hline \hline \hline \hline \\ \hline $	G3	26	23.64	
T3/T4 49 44.55 Size of primary tumour [cm]: \leq 9 58 52.73 \geq 10 52 47.27 M \pm SD 9.23 \pm 3.60 Me [Q1-Q3] 9 [6-12] MinMax. 3-17 Angioinvasion: No 58 52.73 Yes 52 47.27	Depth of invasion:			
Size of primary tumour [cm]: ≤ 9 58 52.73 ≥ 10 52 47.27 M \pm SD 9.23 ± 3.60 Me [Q1-Q3] 9 [6-12] MinMax. 3-17 Me [Q1-Q3] 9 [6-12] Angioinvasion: 58 52.73 Yes 52 47.27	T1/T2	61	55.45	
	T3/T4	49	44.55	
$\begin{tabular}{ c c c c c } \hline $$ \ge 10$ & 52 & 47.27 \\ \hline $$ M \pm SD$ & 9.23 ± 3.60 \\ \hline $$ Me [Q1-Q3]$ & $9[6-12]$ \\ \hline $$ MinMax.$ & $3-17$ \\ \hline $$ M$	Size of primary tumour [cm]:			
M ± SD 9.23 ±3.60 Me [Q1-Q3] 9 [6-12] MinMax. 3-17 Angioinvasion:	<u>≤</u> 9	58	52.73	
Me [Q1-Q3] 9 [6-12] MinMax. 3-17 Angioinvasion:	≥10	52	47.27	
MinMax. 3-17 Angioinvasion:	M ± SD	9.23 ±3.60		
Angioinvasion: No 58 52.73 Yes 52 47.27	Me [Q1–Q3]	9 [6–12]		
No 58 52.73 Yes 52 47.27	Min.–Max.	3–17		
Yes 52 47.27	Angioinvasion:			
	No	58	52.73	
Regional LN involvement:	Yes	52	47.27	
	Regional LN involvement:			
No 59 53.64	No	59	53.64	
Yes 51 46.36	Yes	51	46.36	
Perineural invasion:	Perineural invasion:			
No 61 55.45	No	61	55.45	
Yes 49 44.55	Yes	49	44.55	

For visualisation of protein expression, the sections were treated with a BrightVision detection system and Permanent AP Red Kit (Zytomed). Mayer's haematoxylin was used to counterstain the nuclei.

Semi-quantitative analysis of AGK expression in colon adenocarcinoma

The scores were assigned separately for the stained area and for the intensity of the immunohistochemical reaction. Quantification connected to the stained area of the tissue section was performed as follows: (1) < 33% of cells showed immunoreaction, (2) 33–66% of the cells had positive reaction to vimentin, and (3) > 66% of the cells were positive. The intensity of the immunohistochemical reaction was

quantified as follows: (1) absent or weak, (2) moderate, and (3) strong. Each tissue section was typified by a final grade derived from the multiplication of the stained area and the intensity of the staining. The AGK expression was considered to be absent/low for grade 1; moderate for grades 2, 3, and 4; and strong for grades 6 and 9.

Survival analysis

Survival analysis was conducted in 110 patients. The survival curves were generated using the Kaplan-Meier method. The overall survival (OS) was defined as the length of time between surgery and death. The follow-up period was 60 months. Patients alive were censored at 5 years.

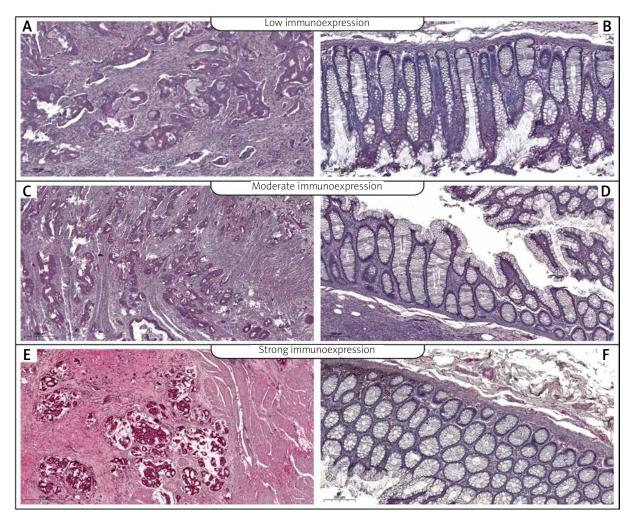

Figure 1. Immunohistochemical expression of AGK protein in tumour tissue; **A**, **B** – weak expression of AGK protein in colon adenocarcinoma (**A**) and adjacent non-pathological colon mucosae (**B**), **C**, **D** – moderate expression of AGK protein in colon adenocarcinoma (**C**) and adjacent non-pathological colon mucosae (**D**), **E**, **F** – strong expression of AGK protein in colon adenocarcinoma (**E**) and adjacent non-pathological colon mucosae (**F**)

Parameter		The imm	The immunoexpression level of AGK		
		1	2	3	
Age [years]:	≤ 62	25	21	7	<i>p</i> = 0.026
		47.17%	39.62%	13.21%	
	≥ 63	22	15	20	
		38.60%	26.32%	35.09%	
Gender:	Female	25	16	13	<i>p</i> = 0.575
		46.30%	29.63%	24.07%	
	Male	22	20	14	
		39.29%	35.71%	25.00%	
Location of tumour:	Proximal	20	21	15	<i>p</i> = 0.196
		35.71%	37.50%	26.79%	
	Distal	27	15	12	
		50.00%	27.78%	22.22%	
	Rectum	0	0	0	
		0.00%	0.00%	0.00%	
Grade:	G1	44	0	0	<i>p</i> < 0.001
		100.00%	0.00%	0.00%	
	G2	3	30	7	
		7.50%	75.00%	17.50%	
	G3	0	6	20	
		0.00%	23.08%	76.92%	
Depth of invasion:	T1/T2	35	20	6	<i>p</i> < 0.001
		57.38%	32.79%	9.84%	
	T3/T3	12	16	21	
		24.49%	32.65%	42.86%	
Size of primary	≤ 9	46	9	3	<i>p</i> < 0.001
tumour [cm]:		79.31%	15.52%	5.17%	
	≥ 10	1	27	24	
		1.92%	51.92%	46.15%	
Angioinvasion:	No	39	16	3	<i>p</i> < 0.001
		67.24%	27.59%	5.17%	
	Yes	8	20	24	
		15.38%	38.46%	46.15%	
Regional LN involvement:	No	46	12	1	<i>p</i> < 0.001
		77.97%	20.34%	1.69%	
	Yes	1	24	26	
		1.96%	47.06%	50.98%	
Perineural invasion:	No	39	19	3	<i>p</i> < 0.001
		63.93%	31.15%	4.92%	
	Yes	8	17	24	
		16.33%	34.69%	48.98%	

Table II. Correlations between AGK immunoexpression and clinicopathological characteristics in colon adenocarcinoma patients

H – Kruskal-Wallis test, Z – U Mann-Whitney test, R – Spearman's rank correlation coefficient.

0 10 20 30 40 50 Overall survival (OS) Figure 2. Kaplan-Meier survival curves of colon adenocarcinoma patients with different expres-

sion of AGK protein; follow-up period 60 months

Statistical analysis

Statistical analyses were conducted using Statistica 9.1 (StatSoft, Poland). The clinical characteristics of the patients in relation to AGK immunoreactivity were assessed by performing the Kruskal-Wallis test and U Mann-Whitney test. Additionally, using Spearman's rank correlation coefficient, the relationship between the immunoexpression of vimentin and age and grade of tumour differentiation was assessed. The Kaplan-Meier method was used to study survival curves, and the long-rank test to compute differences between the curves.

Results

To investigate the clinicopathological and prognostic roles of AGK expression, the immunohistochemical analysis was performed in colon cancer tumour samples and adjacent non-pathological mucosa (Figure 1). It should be noted that in non-pathological colon mucosa the expression was described as low, whereas low, moderate, and strong levels of AGK expression were demonstrated in well, moderately, and poorly differentiated tumours (Figure 1). Among the 110 samples, 47 (42.73%) showed a low immunohistochemical reaction, 36 (32.73%) demonstrated moderate immunoreactivity, and 27 (24.54%) revealed strong expression of AGK protein. The relationships between AGK levels and each clinicopathological parameter are summarised in Table II. As revealed, the level of the AGK immunohistochemical reactivity was correlated with the grade of the histological differentiation (H [2.110] = 90.451; p < 0.001). A strong expression of AGK protein was detected more frequently in patients with G3 tumours than in patients with G2 tumours. As revealed by the statistical analyses, a significant difference was detected also between the patients with G1 tumour and those with G2. In the G2 patients a strong reactivity was described more frequently. Moreover, the significance was also detected between patients with G1 and G3 tumours. The strong level of AGK expression was also detected in patients with T3/T4 depth of invasion (Z = -3.930, p < 0.001). Furthermore, the patients with the presence of angioinvasion, perineural invasion and regional lymph node involvement demonstrated higher levels of AGK immunoreactivity (all p < 0.001). Interestingly, a correlation was detected between the level of AGK reactivity and the size of primary tumour. Patients with the larger size of tumour $(\geq 10 \text{ cm})$ demonstrated higher levels of AGK reactivity. The statistical evaluation of AGK immunoexpression according to age, sex, and tumour location revealed no significant difference among these variables (all *p* > 0.05; Table II).

The Kaplan-Meier survival analysis showed that the 5-year OS rate in the group of patients with low AGK immunoreactivity was significantly longer than that for patients with moderate or strong AGK protein expression (p < 0.001; Figure 2). The mean OS rate was 39.091 months (95 CI: 35.166-43.016), and the median OS rate was 44 months (95 Cl: 29.439–58.561). The 5-year OS for patients with a low, moderate, or strong AGK immunoexpression was 78.7%, 13.9%, and 0%, respectively. The low-AGK expression patients had a mean survival time of 59.149 months (95% CI: 58.590-59.708), whereas the strong-AGK expression groups had an average survival time of 13.8015 months (95% CI: 10.367-17.262). In the univariate analysis the age, grade of tumour differentiation, depth of invasion, size of primary tumour, angioinvasion, perineural invasion, regional lymph node involvement, and AGK immunoexpression were found to be significantly associated with reduced 5-year OS. However, a multivariate analysis demonstrated that grade of tumour differentiation (HR = 5.985; 95% CI: 2.901–12.35, *p* < 0.001), depth of invasion (HR = 0.441; 95% CI: 0.251–0.773, *p* = 0.004), and AGK immunoexpression (HR = 2.098; 95% CI: 1.168-3.77, p = 0.013) were independent risk factors for worse survival (Table III).

Discussion

As revealed by a great number of studies, the high expression of AGK is correlated with poor clinical outcomes in cancer patients. Therefore, the expression of

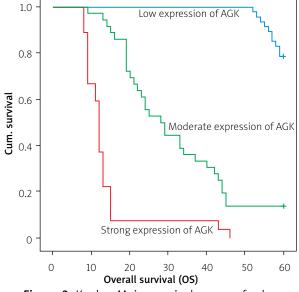

Prognostic parameter	Univariate analysis			Multivariate analysis			
_	HR	95% CI	P-value	HR	95% Cl	P-value	
Age (> 62 vs. ≤ 62)	1.829	1.124–2.976	0.015	1.607	0.960–2.692	NS	
Gender (male vs. female)	0.883	0.549–1.421	NS	-	_	-	
Location of tumour (distal vs. proximal)	1.084	0.674–1.746	NS	-	_	-	
Grade	10.704	6.487–17.664	< 0.001	5.985	2.901–12.35	< 0.001	
Depth of invasion	1.941	1.204–3.129	0.006	0.441	0.251–0.773	0.004	
Size of primary tumour (> 9 vs. \leq 9)	10.699	5.847–19.577	< 0.001	1.381	0.579–3.292	NS	
Angioinvasion (yes vs. no)	5.459	3.224–9.244	< 0.001	2.592	0.638–10.536	NS	
Regional LN involvement (yes vs. no)	16.315	8.718–30.532	< 0.001	2.411	0.963–6.035	NS	
Perineural invasion (yes vs. no)	4.790	2.881–7.964	< 0.001	0.801	0.213–3.01	NS	
AGK immunoexpression	6.852	4.681-10.030	< 0.001	2.098	1.168-3.77	0.013	

Table III. Univariate and multivariate analyses of various prognostic parameters in colon cancer patients using Cox regression analyses

AGK has emerged as a prognostic factor for patient survival [4–10]. Our immunohistochemical assessment revealed that AGK was strongly expressed in colon adenocarcinoma tissues in comparison to non-pathological colon specimens. Furthermore, the high level of AGK immunoexpression was demonstrated to be clearly corelated with the malignancy-related clinicopathological factors and 5-year OS rate of patients. The high immunoexpression of AGK was significantly related to advanced histological tumour grade. Spearman rank correlation showed a statistical difference between the patients with G1 tumours and those with G2 tumours, and between patients with G1 tumours and those with G3 tumours. Moreover, a difference was noted between G2 and G3 tumours. In these cases, patients with G3 tumours were described by a strong level of AGK as well. It should be noted that a strong level of AGK immunoreactivity was also described in the patients with larger tumour size, advanced pTNM stage, the presence of angioinvasion and perineural invasion, and positive regional lymph node status (all p < 0.001). Importantly, the low-AGK expression group revealed a better prognosis in comparison to the patients with strong expression of this protein. The multivariate analysis revealed that the immunohistochemical level of AGK expression may function as an independent prognostic factor in patients with colon adenocarcinoma.

Several studies revealed that enhanced expression of AGK in cancerous tissue is associated with cell proliferation and tumourigenicity probably via FOXO1 or JAK/STAT signalling [13, 14]. Moreover, Cui *et al.* reported that AGK activated the NF- κ B signalling pathway to enhance angiogenesis and inhibited apoptosis in hepatocellular carcinoma [15]. Murph *et al.* have demonstrated that LPA, the product of AGK decreased nuclear localization and the presence of the p53 tumour suppressor in A549 lung carcinoma cells [16, 17]. This product may also have an effect on proliferation and invasion in endometrial carcinoma and hepatocellular carcinoma [18, 19]. Ectopic expression of AGK activated gastric cancer cell proliferation and epithelial-mesenchymal transition under in vitro conditions. Interestingly, knockdown of AGK expression showed the opposite results in nude mouse tumour cell xenograft growth. Moreover, in gastric cancer patients AGK expression was associated with tumour cell de-differentiation and poor overall survival [20]. Therefore, AGK may be a potential cancer therapeutic target. The results of our study demonstrated that expression of AGK is clearly upregulated in colon adenocarcinoma samples. Moreover, this expression is related to factors associated with tumour aggressiveness and metastatic abilities.

It should be noted that there were some limitations to our study. First, it should be pointed out there are unidentified and limitless agents such as environmental factors, which might result in a bias. Secondly, our patients were only from the Caucasian population, especially individuals living in Poland. It would be ideal to expand this study among other populations in the future to confirm our findings.

Conflict of interest

The authors declare no conflict of interest.

References

- 1. Xi Y, Xu P. Global colorectal cancer burden in 2020 and projections to 2040. Transl Oncol 2021; 14: 101174.
- Lv Z, Liang Y, Liu H, et al. Association of chemotherapy with survival in stage II colon cancer patients who received radical surgery: a retrospective cohort study. BMC Cancer 2021; 21: 306.

- 3. Chu B, Hong Z, Zheng X. Acylglycerol kinase-targeted therapies in oncology. Front Cell Dev Biol 2021; 9: 659158.
- 4. Spiegel S, Milstien S. Critical role of acylglycerol kinase in epidermal growth factor-induced mitogenesis of prostate cancer cells. Biochem Soc Trans 2005; 33: 1362-5.
- 5. Li J, Yang L, Song L, et al. Astrocyte elevated gene-1 is a proliferation promoter in breast cancer via suppressing transcriptional factor FOXO1. Oncogene 2009; 28: 3188-96.
- Wang X, Lin C, Zhao X, et al. Acylglycerol kinase promotes cell proliferation and tumorigenicity in breast cancer via suppression of the FOXO1 transcription factor. Mol Cancer 2014; 13: 106.
- Liu G, Ren X, Gao C, et al. Acylglycerol kinase promotes the proliferation and cell cycle progression of oral squamous cell carcinoma. Mol Med Rep 2015; 12: 2225-30.
- 8. Chi H. miR-194 regulated AGK and inhibited cell proliferation of oral squamous cell carcinoma by reducing PI3K-Akt-FoxO3a signaling. Biomed Pharmacother 2015; 71: 53-7.
- Cui Y, Lin C, Wu Z, et al. AGK enhances angiogenesis and inhibits apoptosis via activation of the NF-κB signaling pathway in hepatocellular carcinoma. Oncotarget 2014; 5: 12057-69.
- Zhu Q, Zhong AL, Hu H, et al. Acylglycerol kinase promotes tumour growth and metastasis via activating the PI3K/AKT/ GSK3β signalling pathway in renal cell carcinoma. J Hematol Oncol 2020; 13: 2.
- Nouh MA, Wu XX, Okazoe H, et al. Expression of autotaxin and acylglycerol kinase in prostate cancer: association with cancer development and progression. Cancer Sci 2009; 100: 1631-8.
- Zeng Y, Kakehi Y, Nouh MA, et al. Gene expression profiles of lysophosphatidic acid-related molecules in the prostate: relevance to prostate cancer and benign hyperplasia. Prostate 2009; 69: 283-92.
- Chen X, Ying Z, Lin X, et al. Acylglycerol kinase augments JAK2/ STAT3 signaling in esophageal squamous cells. J Clin Invest 2013; 123: 2576-89.
- 14. Zhao C, Chen HY, Zhao F, et al. Acylglycerol kinase promotes paclitaxel resistance in nasopharyngeal carcinoma cells by regulating FOXM1 via the JAK2/STAT3 pathway. Cytokine 2021; 148: 155595.
- 15. Cui Y, Lin C, Wu Z, et al. AGK enhances angiogenesis and inhibits apoptosis via activation of the NF-κB signaling pathway in hepatocellular carcinoma. Oncotarget 2014; 5: 12057-69.
- Murph MM, Hurst-Kennedy J, Newton V, et al. Lysophosphatidic acid decreases the nuclear localization and cellular abundance of the p53 tumor suppressor in A549 lung carcinoma cells. Mol Cancer Res 2007; 5: 1201-11.
- Ferraresi A, Esposito A, Girone C, et al. Resveratrol contrasts LPA-induced ovarian cancer cell migration and platinum resistance by rescuing hedgehog-mediated autophagy. Cells 2021; 10: 3213.
- Zhang G, Cheng Y, Zhang Q, et al. ATX-LPA axis facilitates estrogen-induced endometrial cancer cell proliferation via MAPK/ ERK signaling pathway. Mol Med Rep 2018; 17: 4245-52.
- Kaffe E, Magkrioti C, Aidinis V. Deregulated lysophosphatidic acid metabolism and signaling in liver cancer. Cancers (Basel) 2019; 11: 1626.
- 20. Huang S, Cao Y, Guo H, et al. Up-regulated acylglycerol kinase (AGK) expression associates with gastric cancer progression

through the formation of a novel YAP1-AGK-positive loop. J Cell Mol Med 2020; 24: 11133-45.

Received: 27.07.2022 Accepted: 29.09.2022